

HISTOPATHOLOGICAL EVALUATION OF INFLAMMATORY SKIN DISEASES WITH CLINICAL CORRELATION: A HOSPITAL BASED CROSS SECTIONAL STUDY.

Dr.Ashawini

Final year post graduate, department of Pathology, ASRAMS,

Dr.Chaitanya latha sappidi

Asst Professor,ASRAMS

Dr. Gudeli Vahini

Professor & HOD, ASRAMS

Abstract:

Background: Skin diseases are diverse however, most of the conditions are diagnosed based on visual examination and clinical history¹. Skin being the largest organ of the human body presents with diversity of diseases. Majority of the skin diseases can be diagnosed by history, clinical presentation and biochemical investigation without need of histopathology². Clinical manifestations may vary with disease duration and may be ameliorated with treatment.⁵ This situation provides us finding out diagnosis, stages of lesions, pathogenesis and even etiological factors of dermatological diseases. There are many techniques such as histopathology, immunopathology, and electron microscopy for diagnosis of disease after biopsy. Evaluating of all clinical and histopathological findings is important, Diagnosis of skin diseases is not based on just clinical findings but also on histopathological findings.

Aim:

To evaluate age, gender, clinical preliminary diagnoses of patients biopsied and to correlate these with histopathological diagnoses.

Materials and methods:

Study conducted for a period of two years on 107 skin biopsies received at department of pathology in a tertiary care centre. Detailed clinical history was taken and the biopsies were subjected to H&E with special stains and IHC support wherever required.

Results:

107 patients were included in this study. 55 patients were males (52%) and 52 patients (48%) were females. Among inflammatory skin lesions, lichen planus constituted 21 cases of lesions, followed by 22 cases of psoriasis, 8 cases of dermatitis, 7 cases of lupus lesions.

Key words: Histopathological examination, clinical correlation, papulosquamous disorders.

Introduction:

Skin being the largest organ of the human body presents with a number of diverse diseases. Inflammatory disorders of the skin have typically been classified by etiology (suspected or confirmed), clinical features, histologic features (e.g., reaction patterns) & location (site) on the skin².

The integumentary system constitutes the skin (integument) together with its accessory

organs (hair, glands, and nails). The skin acts as a buffer against the external environment and thus is more vulnerable to a variety of disease-causing microorganisms and physical assaults¹³

The clinical presentation of skin diseases is restricted to only few changes, like hyperpigmentation, hypopigmentation, macules, papules, nodules, pustules and few others, the spectrum of histopathology of skin disorder varies widely⁹

The information recorded on the histopathology request form is a crucial data set provided by the treating dermatologist to the reporting pathologist.⁶ Unlike other branches of medicine, dermatologists rely upon fewer investigations while making a diagnosis. Skin biopsy is often considered as confirmatory in case of diagnostic dilemma and is the most common investigation sought by a dermatologist. Hence a high diagnostic accuracy of this investigation is pursued.

It solves diagnostic dilemma, may confirm or exclude life-threatening conditions³. However histopathological examination still remains gold standard for helping the dermatologist in overcoming diagnostic dilemma.¹³

Inflammatory skin diseases are the commonest reason for patients to visit a dermatology clinic¹⁶

In many previous studies having clinicopathological consistency, it is observed that dermatologists have a significantly higher rate of clinical diagnostic accuracy compared to other specialties⁶ Skin diseases are common and account for 10.73 to 27 % of medical complaints (1-3)⁷.

This study has been undertaken to analyze the variety spectrum of skin diseases in our hospital, a tertiary care center.

Materials & methods:

This prospective study was conducted in the Department of Pathology, during the time period of 1 year between May 2022 to May 2023. During this period, 107 skin biopsies were received in our histopathology department.

Clinical data was obtained for all 3mm-4mm skin punch biopsies which were diagnosed on 3-5 microns thick sections, stained with routine Hematoxylin and eosin and were examined under low power - 10x and high power - 40x.

Special stains like PAS, AFB, Mucicarmine, fite farraco which were used wherever necessary.

The result was considered to be "consistent" when the histopathological diagnosis correlated with the provisional clinical diagnosis,

The result was "inconsistent" when the final diagnosis or histopathological diagnosis was not correlating with any of the diagnoses suggested by the provisional clinical diagnosis list, and also when there is mismatch between the histopathological diagnosis and final diagnosis.

Results:

The present study is a retrospective study in which we included all the skin biopsies received at the histopathology section in Pathology department of our institute for the period of one year² A total of 107 skin biopsies were received in histopathology department during May 2022 to May 2023. 2 biopsies among these did not fill the adequacy criteria and hence were not included in the study.

Out of 107 biopsies studied 55 were females and 52 were males

There was a wide age distribution ranging from 0 years to 80 years, with a mean age group of 35.

Out of total 107 biopsies studied 55 were males and 52 were females. There was a wide age distribution ranging from 1.5 years to 78 years . Maximum of 22% of cases were seen in 31-40 yrs

31.7 % presented as dark raised patches /lesions which is followed by dark patches around 14.9% then skin colored patches 13 % and 12 % of hypopigmented patches, 11 with itchy, scaly lesions.

Definite histopathological diagnosis was possible in 105 cases (98.1%). Histopathology was noncontributory in only 2 cases (1.8%). A broad spectrum of histopathological diagnosis was seen comprising of Infectious disorders (11.2%),

eczematous disorders (10.2%), papulosquamous disorders (42.3%), Pigment disorders (10.2%), degenerative diseases (6.2%)

TABLE 1

DIAGNOSIS	MALE	FEMALE	TOTAL	PERCENTAGE
LICHEN PLANUS	12	9	21	19.6
PSORIASIS	15	7	22	20.5
DERMATITIS	1	7	8	7.4
PEMPHIGUS	2	4	6	5.6
DERMAL NEVUS	2	5	7	6.5
SEBORRHOIC KERATOSIS	2	1	3	2.8
PITYRIASIS ROSEA	1	2	3	2.8
LUPUS LESIONS	1	4	5	4.6
VASCULITIS	2	2	4	3.7
MORPHEA	0	3	3	2.8

INFECTIOUS	13	4	17	15.8
&MISCELLANEOUS				
VERRUCA PLANA	2	2	4	3.7
ASHY DERMATOSIS	1	3	4	3.7
ALOPECIA AREATA	1	1	1	1.8

Table 2

DISEASES	HISTOPATHOLOGICALDIAGNOSIS	CLINICAL AGREEMENT	CLINICAL DISAGREEMENT	PROPOSED CLINICAL DIAGNOSIS
LICHEN PLANUS	21	20	1	LICHEN NIDITUS
PSORIASIS	22	22	0	
DERMATITIS	8	5	3	CHEMICAL LEUCODERMA,
DERMITITIS HERPITIFORMIS	2	2	0	
DERMAL NEVUS	7		0	
SEBHORRHOIC KERATOSIS	3	3	0	
LUPUS LESIONS	5	4	1	SARCOIDOSIS
MORPHEA	3	3	0	
MISCELLANEOUS	17	15	2	CONTACT DERMATITIS, ACNE COMEDONICUS.

ALOPECIA

2

2

0

In our study an insight into correlation between clinical examination and histopathological diagnosis showed that histopathology confirmed the clinical diagnosis in 97 cases (92.51%) it gave the diagnosis different from the clinical diagnosis in 7cases (6.49%)

Proposed clinical diagnosis was lichen nidity in one case which was lichen planus on HPE, in 3 cases chemical leukoderma was the proposed clinical diagnosis which turned out to be dermatitis on HPE. Sarcoidosis was the clinical diagnosis which turned out to be lupus lesion on HPE.

LICHEN NIDITUS



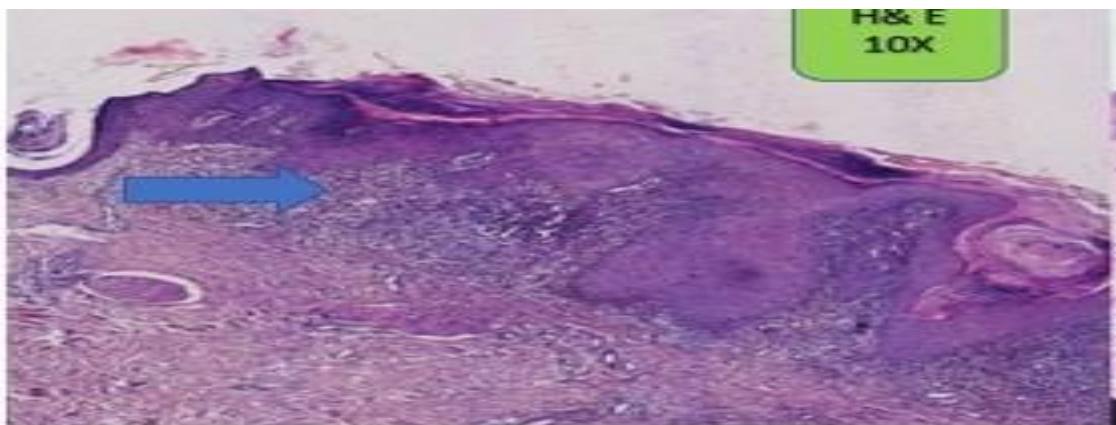

PSORIASIS



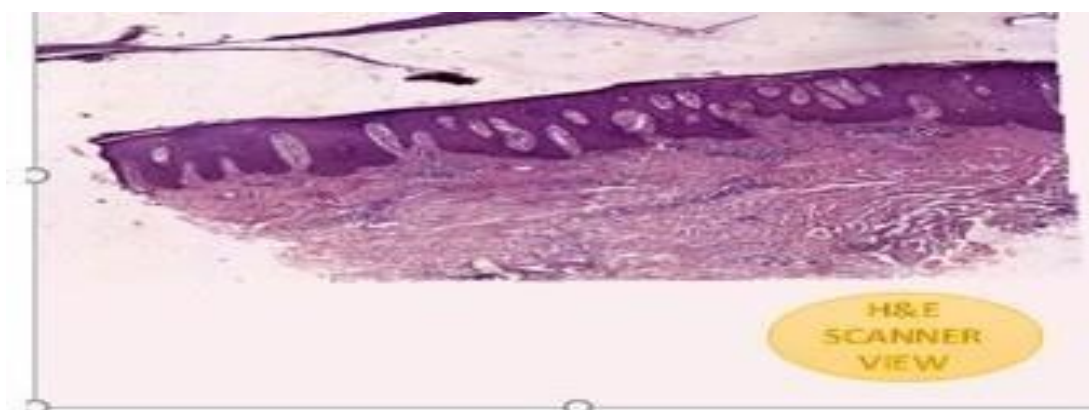

FITE FERRACO STAIN



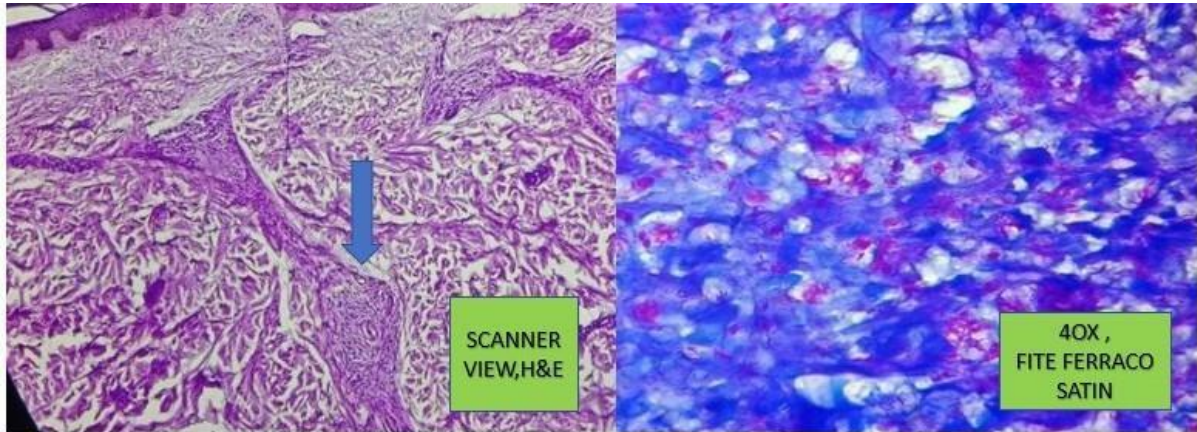

GRANULOMATOUS LESION



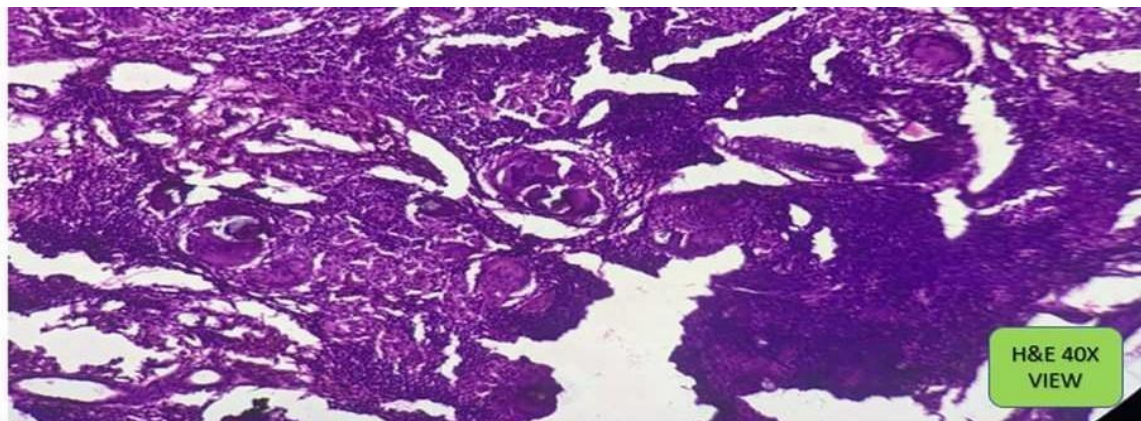

VERRUCA VULGARIS



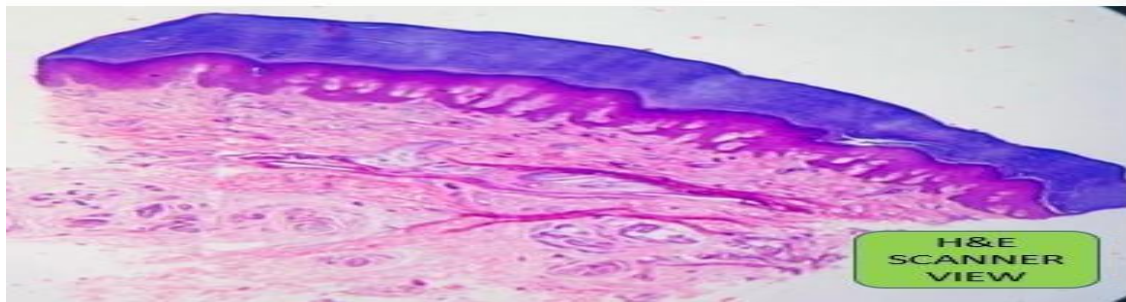

Discussion:

The spectrum of dermatological diseases diagnosed histopathologically in our study is different from the pattern of dermatological diseases diagnosed on clinical basis in OPD. Most of the inflammatory diseases show similar histopathological picture, Therefore special stains, immunofluorescence, and immunohistochemical techniques were used to increase the diagnostic accuracy but joint discussion of the clinical and histopathological findings in the presence of dermatologists and pathologists is essential⁵. Despite many developed instruments, it is still not easy to reach a definitive diagnosis in many cutaneous diseases because of unclear clinical findings.

Skin biopsy is easy, simple, inexpensive and outpatient procedure which provides adequate material for confirmation of the clinical diagnosis and further follow up.

In our study of 107 skin biopsies, male patients outnumbered females. The most common age group was between 31-40 years and the least affected was between 0-10 yrs. In a study of 200 cases by Reddy et al on non-infectious papulosquamous lesions, males were more affected and the most common age group was between 31-40 years.

In this study skin biopsies were categorized into 4 major groups. Among these papulosquamous disorders 42.8% were the most common with maximum cases of psoriasis, similar to papulosquamous disorders in JHA HK1, POKHAREL ET AL study which was around 22.4%.

These findings are similar to the study by Reddy et al on noninfectious erythematous papulosquamous lesions, in which maximum cases were of Psoriasis(42.5%).

In this study clinical diagnosis & histopathological diagnosis discrepancy is seen in 7cases, similar discrepancy is seen in 18 cases in JHA HK1, POKHAREL ET AL study

In our study an insight into correlation between clinical examination and histopathological diagnosis showed that histopathology confirmed the clinical diagnosis in 97 cases (92.51%) it gave the diagnosis different from the clinical diagnosis in 7cases (6.49%)

RUBY VENUGOPAL ET AL⁶ observed a the pathological diagnosis was consistent with the first clinical diagnosis in the majority (47.4%) of cases. The pathological diagnosis was consistent with the second and third clinical diagnoses in 13.9% and 3.7% of the cases, respectively.

In a study done PRIYA GUPTA ET AL. histopathology confirmed clinical diagnosis in 85.8 % cases and was non-contributory in only 5.1% cases. It gave the diagnosis different from clinical diagnosis in 9.1% cases hence emphasizing its vital role in establishing a

definite diagnosis for proper management and treatment.² Maximum clinicopathological agreement was seen in pigmentary disorders, followed by infectious inflammatory dermatoses. While the maximum number of non conclusive and inadequate biopsies was from non infectious inflammatory dermatoses, it emphasizes the importance of performing the skin biopsy at appropriate phase of the disease, from proper site, of proper thickness.

Conclusion :

The diversity of clinical presentation of skin diseases makes histopathological examination necessary. It is also important in confirming an established clinical diagnosis. The skin acts as a buffer against the external environment and thus is more vulnerable to a variety of disease-causing microorganisms and physical assaults. Though in the past decade, the incidence and prevalence of disease has drastically reduced, yet it is still prevalent especially in rural areas and poorer sections of our society

In this study, A good clinical description of the lesion aided the histopathology diagnosis, in cases where differential diagnosis was not provided. The clinical description correlated with the final diagnosis histopathology confirmed clinical diagnosis in 98.1% cases and was noncontributory in only 1.8% cases.

It gave the diagnosis different from clinical diagnosis in 7.49 % cases hence emphasizing its vital role in establishing a definite diagnosis for proper management and treatment. Increasing the number of differentials did not improve the diagnostic accuracy, as evident in this study

Our study is unique because it highlights clinicopathological discrepancies which arose due to overlapping clinical features of various diseases, hence emphasizing the vital role of histopathology for proper diagnosis, management and treatment of the patient.

References:

1. Jha HK, Pokharel A. The Histopathological Spectrum and Clinico-Pathological Concordance in 85 Cases of Skin Biopsy: A Single Center Experience. *Nepal Journal of Dermatology, Venereology & Leprology* 2021;19(1):21-25.
2. Gupta P, Karuna V, Grover K, Rathi M, Verma N, The histopathological spectrum of skin diseases with emphasis on clinicopathological correlation: A prospective study. *IP J Diagn Pathol Oncol* 2018;3(2):91-95
3. Agrawal, S., Mishra, K. B., & Gupta, C. M. (2018). Histopathological spectrum of non-infectious erythematous, papulo-squamous lesions: at a tertiary care institute. *International Journal of Research in Medical Sciences*, 6(6), 2072– 2075
4. Aslan C, Göktay F, Mansur AT, Aydınöz IE, Güneş P, Ekmekçi TR. Clinicopathological consistency in skin disorders: a retrospective study of 3949 pathological reports. *J Am Acad Dermatol*. 2012 Mar;66(3):393-400. doi: 10.1016/j.jaad.2010.12.031. Epub 2011 Dec 3. PMID: 22142653.

5. Venugopal, Ruby & Shankar, Prerna & Pathania, Vikas. (2020). Clinicopathological correlation in the diagnosis of skin diseases: A retrospective study. Medical Journal of Dr. D.Y. Patil Vidyapeeth. 13. 648. 10.4103/mjdrdypu.mjdrdypu_5_20.
6. Campbell GA, Sauber L. Getting the most from dermatopathology. Vet ClinNorth Am Small Anim Pract. 2007 Mar;37(2):393-402, viii. doi: 10.1016/j.cvsm.2006.11.007. PMID: 17336681.
7. .Mamatha .k, Susmitha S, Patil V ., Sathyashree K. V, B.s D, Histopathological spectrum of dermatological lesions – An experience attertiary care centre. *IP Arch Cytol Histopathol Res* 2018;3(2):83-88
8. .Bajaj P, Waghachare SA and Ukey A. Spectrum of Non Neoplastic Skin Diseases: A Histopathology Based Clinicopathological Correlation Study at aTertiary Health Care Centre. MVP J. Med. Sci. 2019; 6(2):225-230.
9. . Metin, M.Sami & Atasoy, Mustafa. (2018). The importance of clinical and histopathological correlation in the diagnosis of skin diseases: An eleven years' experience. Annals of Medical Research. 1. 10.5455/annalsmedres.2018.11.264.
10. Mruthyunjayappa, Smitha; Mahantappa, Hemalata; Gopal, M. G.; Venugopal, Suguna Belur. A Study of Spectrum of Histopathological Features in Patients Presenting with Hyperpigmented Skin Lesions. Archives of Medicine and Health Sciences 4(2):p 189-195, Jul–Dec 2016. | DOI: 10.4103/2321- 4848.196195
11. Cerroni L, Argenyi Z, Cerio R, Facchetti F, Kittler H, Kutzner H, Requena L, Sanguenza OP, Smoller B, Wechsler J, Kerl H. Influence of evaluation of clinical pictures on the histopathologic diagnosis of inflammatory skin disorders. J Am Acad Dermatol. 2010 Oct;63(4):647-52. doi: 10.1016/j.jaad.2009.09.009. PMID: 20846566.
12. Brinster NK. Dermatopathology for the surgical pathologist: a pattern-based approach to the diagnosis of inflammatory skin disorders (part II). Adv Anat Pathol. 2008 Nov;15(6):350-69. doi: 10.1097/PAP.0b013e31818b1ac6. PMID:18948765.
13. Mehta S, Singal A, Singh N, Bhattacharya SN. A study of clinicohistopathological correlation in patients of psoriasis and psoriasiform dermatitis. Indian J Dermatol Venereol Leprol 2009;75:100
14. Narang, Sanjeev. (2015). An evaluation of histopathological findings of skin biopsies in various skin disorders Sanjeev Narang,. Annals of Pathology and Laboratory Medicine (APALM). Vol 2, No 1 (2015)
15. Umarji, Seema^a; Ravikumar, Gayatri^a; Antony, Meryl^b; Tirumalae, Rajalakshmi^a. Comparison of clinical diagnosis with histopathology in inflammatory skin diseases: a retrospective study of 455 cases. Egyptian Journal of Dermatology and Venereology 38(1):p 37-41, January-June 2018. |DOI: 10.4103/ejdv.ejdv_62_16

16. Shenoi SD, Prabhu S. Role of cultural factors in the biopsychosocial model of psychosomatic skin diseases: an Indian perspective. Clin Dermatol. 2013 Jan-Feb;31(1):62-5. doi: 10.1016/j.clindermatol.2011.11.008. PMID: 23245975
17. Am, Tangaza & Sahabi, Saddik & Jn, Legbo & Dahiru, Abubakar. (2016). HISTOPATHOLOGICAL PATTERN OF SKIN LESIONS IN USMANU DANFODIYO UNIVERSITY TEACHING HOSPITAL SOKOTO, NIGERIA
18. Mathur MC, Ghimire RB, Shrestha P, Kedia SK. Clinicohistopathological correlation in leprosy. Kathmandu Univ Med J (KUMJ). 2011 Oct-Dec;9(36):248-51. doi: 10.3126/kumj.v9i4.6338. PMID: 22710532.
19. Agarwal D, Singh K, Saluja SK, Kundu PR, Kamra H, Agarwal R. Histopathological Review of Dermatological Disorders with a Keynote to Granulomatous Lesions: A Retrospective Study. Int J Sci Stud 2015;3(9):66-69.
20. Mehar R, Jain R, Kulkarni CV, Narang S, Meena M, Patidar H. Histopathological study of dermatological lesions- A retrospective approach. Int J Med Sci Public Health. 2014;3:1082-5.
21. Shenoi SD, Prabhu S. Role of cultural factors in the biopsychosocial model of psychosomatic skin diseases: An Indian perspective Clin Dermatol. 2013;31:62–5
22. Mosher DB, Fitzpatrick TB, Hori Y, Ortonne JPFitzpatrick TB, Isen AZ, WolffK, Freedberg IM, Austen KF. Disorders of pigmentation Dermatology in General Medicine. 19934th New York McGraw-Hill:903
23. Rajaratnam R, Smith AG, Biswas A, Stephens M. The value of skin biopsy in inflammatory dermatoses. Am J Dermatopathol. 2009 Jun;31(4):350-3. doi: 10.1097/DAD.0b013e31819b3e0c. PMID: 19461238.
24. Sellheyer K, Bergfeld WF. A retrospective biopsy study of the clinical diagnostic accuracy of common skin diseases by different specialties compared with dermatology. J Am Acad Dermatol. 2005 May;52(5):823-30. doi: 10.1016/j.jaad.2004.11.072. PMID: 15858472.
25. Balasubramanian, P. , Chandrashekar, L. , Thappa, D. M. , Jaisankar, T. J. ,Malathi, M. , Ganesh, R. N. & Singh, N. (2015). *International Journal of Dermatology*, 54 (8), 939-943. doi: 10.1111/ijd.127